

**Parietal
Pericardium**

**Visceral
Pericardium**

**Parietal
Peritoneum**

**Visceral
Peritoneum**

Parietal Pleura

Visceral Pleura





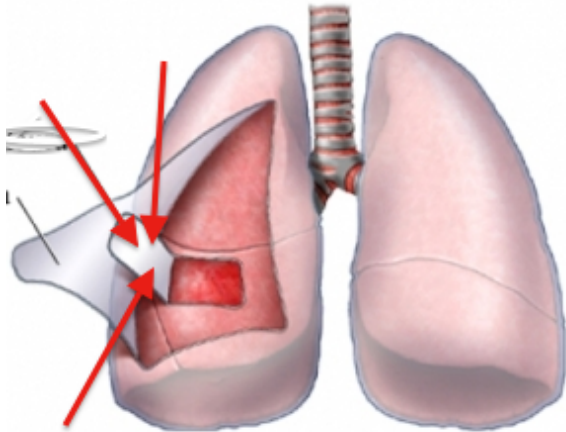

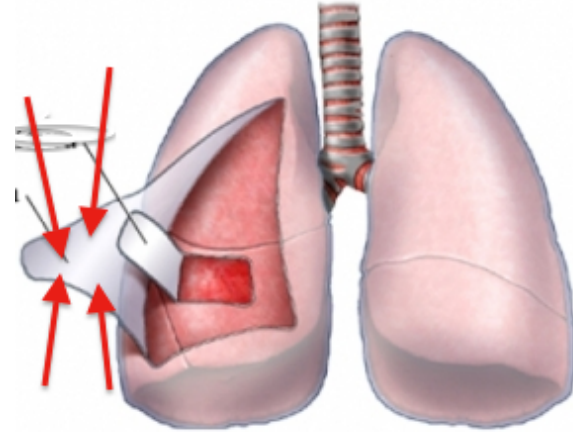

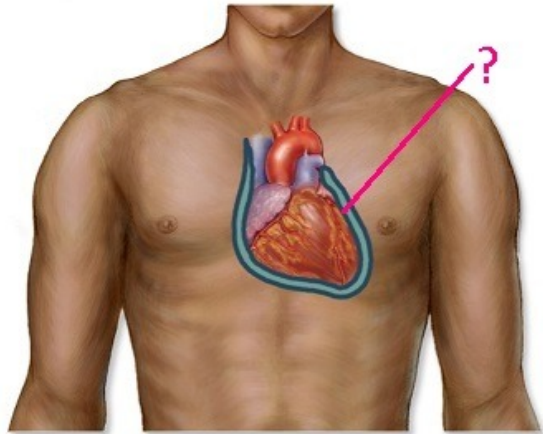

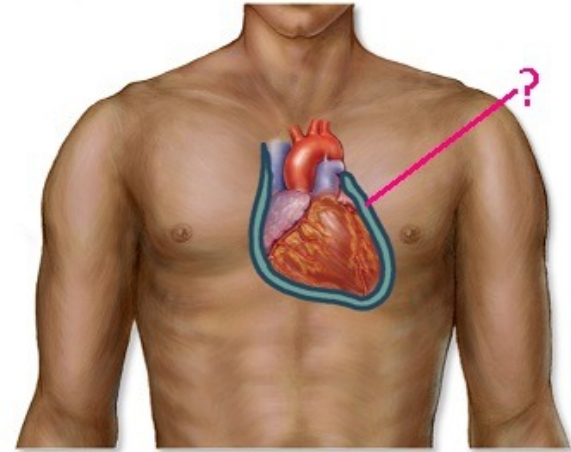

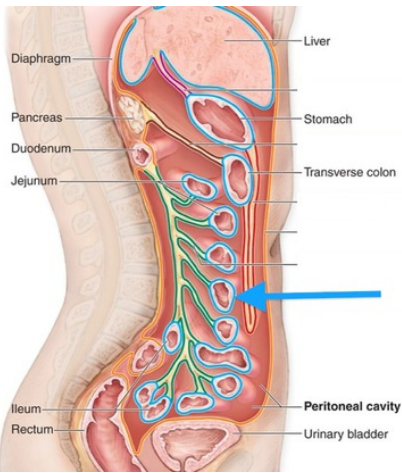

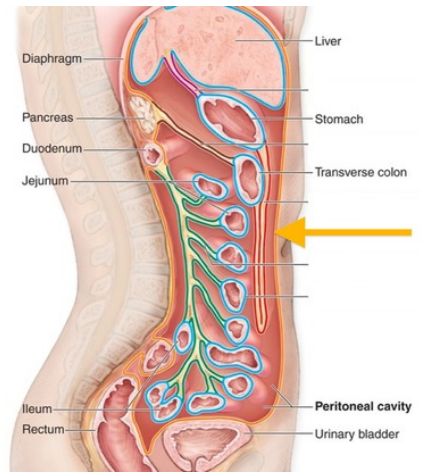

**Outer serous
membrane
surrounding the
heart**

**Inner serous
membrane closest
to the heart**

**Outer serous
membrane that
lines the
abdominopelvic
cavity**

**Inner serous
membrane that
surrounds much of
the abdominal viscera**

**Outer serous
membrane lining
the thoracic cavity**

**Inner serous
membrane
covering the lungs**

